

Comparative Histerosalpangographic and 3D Images of Septate and Unicornuate Uterus

Firoozeh Ahmadi, M.D.\*

Reproductive Imaging Division, Endocrinology and Female Infertility Department, Royan Institute

Comparative images of the septate uterus



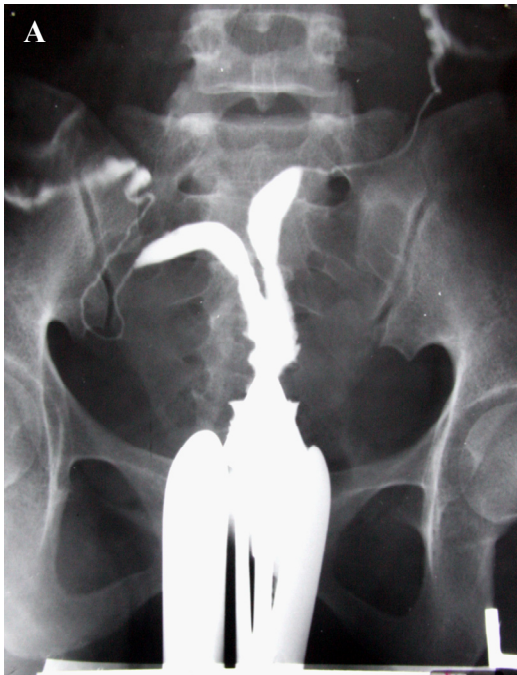

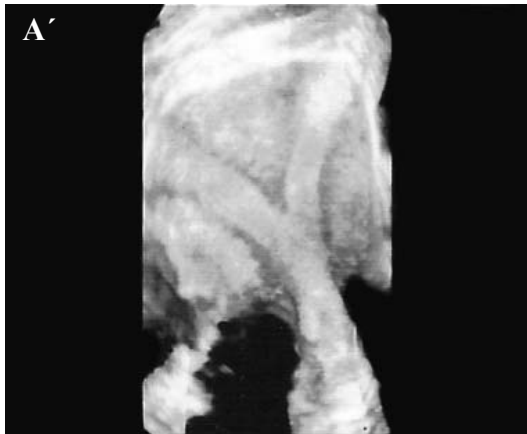

A: Radiographic image (HSG)  
A': 3D ultrasound image in the coronal plane

Comparative images of the unicornuate uterus



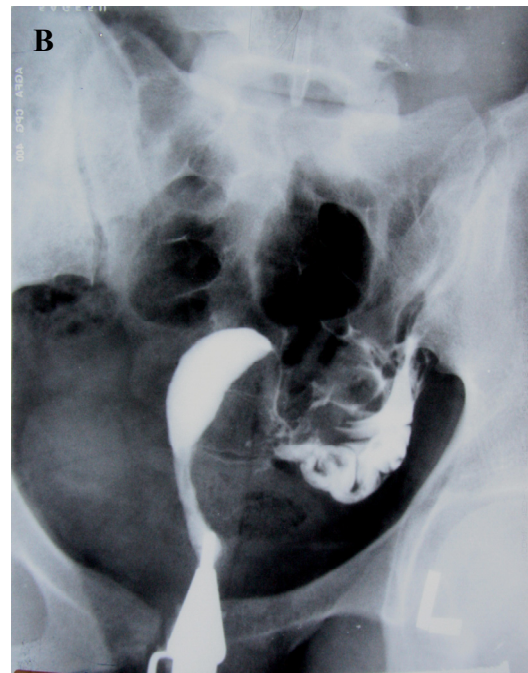

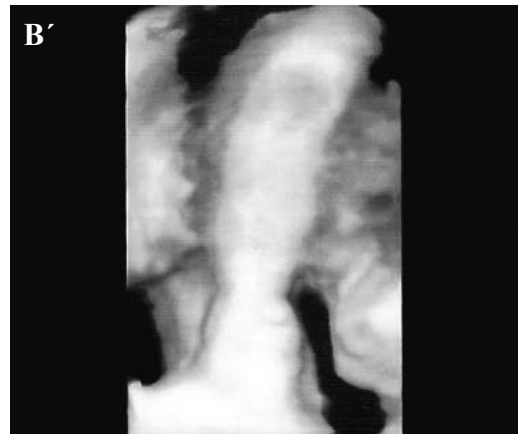

B: Radiographic image (HSG)  
B': 3D ultrasound image in the coronal plane

\* Corresponding Address: P.O.Box: 19395-4644, Diagnostic Imaging Division, Endocrinology and Female Infertility Department, Royan Institute, Tehran, Iran  
Email: f\_ahmadi@royaninstitute.org

